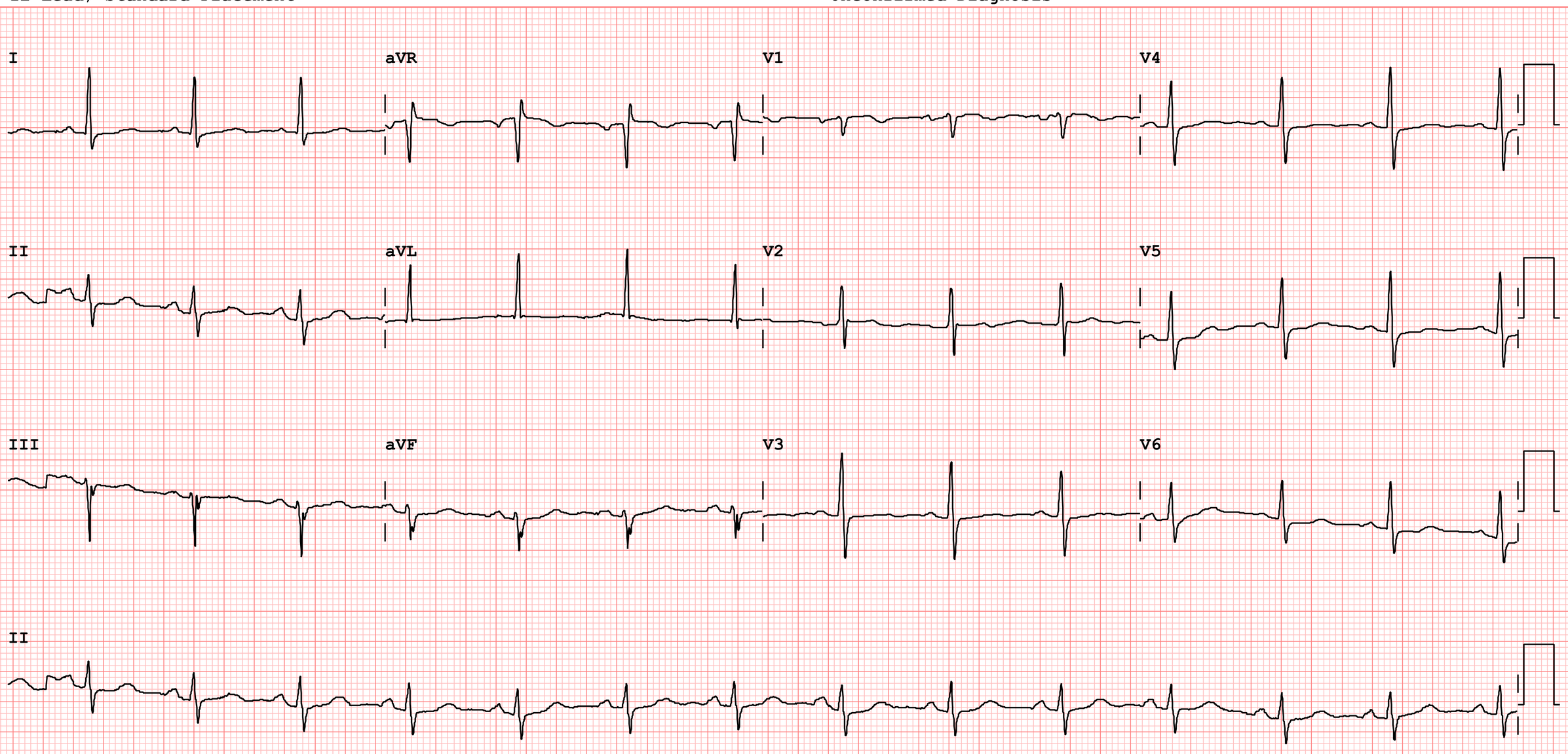
THUMULA SUJATHA 02/11/2022 10:58:33

60 Years Female SRINIVASA HEART CENTRE,HNK,WGL.

Rate	83	. SINUS RHYTHM	normal P axis, V-rate 50- 99
RR	723	. BORDERLINE LEFT AXIS DEVIATION	QRS axis (-15,-29)
PR	153	. ABNORMAL R-WAVE PROGRESSION, EARLY TRANSITION	QRS area>0 in V2
QRSD	95	. BORDERLINE REPOLARIZATION ABNORMALITY	ST dep & abnormal T
QT	377	. BASELINE WANDER IN LEAD(S) II,III,aVF,V1,V5,V6	
QTcB	443		
QTcF	420		
--AXIS--			
P	60		
QRS	-23		
T	69		

- BORDERLINE ECG -

12 Lead; Standard Placement Unconfirmed Diagnosis



Device: Speed: 25 mm/sec Limb: 10 mm/mV Chest: 10.0 mm/mV F 60~ 0.15-150 Hz 100B CL P?